Primary Intramuscular Hydatid Cyst of the thigh Muscle – a Rare Case Report

Radhey Sankhala¹, Sangeeta Saxena², Dharmraj Meena³, Harsh vardhan khokhar⁴, Devendra Khatana⁵

¹Resident, Department of Radiodiagnosis, Govt. Medical College and Associated Group of Hospitals, Kota ²Professor and Head, Department of Radiodiagnosis, Govt. Medical College and Associated Group of Hospitals, Kota

³Associate Professor, Department of Radiodiagnosis, Govt. Medical College and Associated Group of Hospitals,

⁴Assistant professor, Department of Radiodiagnosis, Govt. Medical College and Associated Group of Hospitals, Kota

Abstract: Primary muscular hydatidosis is very a rare condition and it is difficult to diagnose due to lack of typical radiological findings. The possibility of hydatid disease should always be kept in mind in the differential diagnosis of a cystic mass in the muscle especially in patients from endemic areas.

Key words: Daughter cyst; echinococcosis; hydatid; infestation; intramuscular; scolices.

I. Introduction

Hydatidosis is a zoonotic infection caused by Echinococcus granulosus. Human cystic echinococcosis is still endemic in some areas of the Rajasthan. Muscular localization of the hydatid cyst is very rare and is usually secondary to hepatic or pulmonary disease, and can cause a variety of diagnostic problems. These cysts appear as slow-growing masses of the soft tissue. A hydatid cyst has three layers. The outer pericyst is composed of modified host cells that form a rigid protective zone only a few millimeters thick. The middle, acelluar laminated, about 2 mm thick membrane resembles the white of a handboiled egg and is easily ruptured. It permits the passage of nutrients but is impervious to bacteria. Disruption of the laminated membrane predisposes to infection. The inner, germinal or germinative layer is thin and translucent. It produces the laminated membrane and the scolices that represent the larval stage.

Case Report

Fourty two year female presented with a progressively increasing swelling in the left thigh since one year, came to surgical outdoor patient department (OPD), Medical college hospital, Kota. On physical examination, there was a localized intramuscular swelling occupying the anterior medial compartment of left mid thigh. It measured 10 cm x 7 cm, cystic in consistency. The clinical possibilities of soft tissue sarcoma and hematoma of muscle were kept. Then patient came to radiodiagnosis department for ultrasound of those thigh swelling. There were no other positive clinical findings. The Ig-enzyme-linked immunosorbent assay(Ig-ELISA) test and fine needle aspiration cytology (FNAC) were not done. Other routine laboratory tests were normal. On ultrasound examination a solitary, well-defined rounded cystic lesion having internal daughter cysts, in muscle planes of left thigh, suggestive of hydatid cyst. Chest X-ray and abdominal ultrasound ruled out the presence of hydatid cyst of lungs and abdominal viscera. Thus, the diagnosis of primary echinococcosis of left thigh was made. On computerized tomography(CT) examination fluid attenuating cystic lesion with septations and daughter cysts was visualised. The cyst was shown hyperattenuating internal septae; representing a spoke wheel pattern of a cyst.On magnetic resonance imaging (MRI) examination the left thigh lesion on T1weighted images was shown mixed low signal and T2 weighted images intense high signal loculated daughter cysts with septae.

The patient was operated on the basis of possible diagnosis of a hydatid cyst. On exploration, a solitary masswithin adductor magnus muscle of left thigh with pearly white muscle free wall was found and it was excised. The left cavity was thoroughly irrigated with hypertonic saline solution for ten minutes. On section and gross examination of mass were seen as multiple pearly white translucent cysts with gelatinous material. Histologically, the thigh lesion was characterized by a conglomerate of small vesicles and cysts demarcated by a thin laminated layer with an inner germinative layer.

 $^{^5}$ Resident, Department of Radiodiagnosis, Govt. Medical College and Associated Group of Hospitals, Kota

II. Discussion

The hydatidosis is aparasitic disease; that occurs by members of the tape worms (cestodes) parasites. Those are caused by Echinococcus granulosus and multilocularis infestations^[1]. The parasite may affect any organ; however, skeletal muscle is supposed to be an unfavorable site for infestation because of its high lactic acid concentration^[2].Primary involvement of skeletal muscles is very rare; it has been reported in about 2%–3% of all patients^[3]. The parasite has to cross pulmonary and hepatic barriers to reach the muscles. Hydatid cystis gradually grow intramuscular and may mimic a soft tissue tumor^[4]; thus, the diagnosis of soft tissue hydatid cysts is very suspicious. Ultrasonography of the abdomen still remains the good noninvasive screening tool to find the primary site of the disease and may confirm the diagnosis of hydatid disease by demonstrating the pathognomonic daughter cvsts^[5]. The CT appearance of the hydatid cvst is not diagnostic as it may mimic malignant and benign conditions such as congenital cyst, pseudocyst or hematomas [6,7]. However, the presence of daughter cysts, germinal epithelium detachment and calcification may confirm the diagnosis. Similarly, MRI can reveal a cystic mass containing daughter cysts, with rim sign and —water lilly sign^[8]. The different type of serological tests like indirect haem-agglutination test (IHA), latex agglutination and enzyme-linked immunosorbent assay (ELISA) are used to establish the diagnosis and postoperative follow-up of the disease with a specificity of 97 %, with IgG-ELISA being the most sensitive with a sensitivity of 83.5%. Similarly, eosinophilia is detected only in 50% of the patients; however, the best way to establish the diagnosis is the direct visualization of parasitic elements in the surgically resected pathological specimen [9].

The conventional treatment of muscular hydatid cysts is surgical; however, it may require an extensive surgical resection, and a need of general anaesthesia is inevitable. Preoperative medical treatment may sterilize the cyst cavity and might decrease the intraoperative complication of spillage and consequential anaphylaxis. Intraoperative irrigation of 0.5% cetrimide, 15% hypertonic saline and 0.5% silver nitrate solution, previous to cyst opening may kill the daughter cysts and further reduces the risk of dissemination and anaphylactic reaction. Recently, percutaneous treatment of muscular hydatid disease has been carried out with great success ^[9]. Even though mortality directly due to echinococcosis is very low, it can produce a very disabling morbidity. A mortality rate between 0.29 and 0.6% has been reported ^[10]. The recurrence rate of this disease is still relatively high accounting for about 10% ^[10].

III. Conclusion

Hydatid disease can affect any organ in the body; the infestation may mimic a soft tissue tumor and therefore, we should be highly suspicious of this disease before making any other diagnosis as soft tissue mass or cystic neoplasm.

References

- [1] Mirdha BR, Biswas A. Echinococcosis: Presenting as palpable lumps of breast. Indian J Chest Dis Allied Sci 2001; 43: 2.
- [2] Duncan GJ, Tooke SM. Echinococcus infestation of the biceps brachii. Clin. Orthop 1990; 261: 247-250.
- [3] Ammari FF, Khasawneh Z, Salem MK, et al. Hydatid disease of the musculoskeletal system. Surgery 1998; 124:934-7.
- [4] Sahni JK, Jain M, Bajaj Y, Kumar V, Jain A. Submandibular hydatid cyst caused by Echinococcus oligarthus. J Laryngol Otol 2000; 114: 473-476.
- [5] Niron EA, Ozer H. Ultrasound appearances of liver hydatid disease. BJR 1981; 54: 335-338.
- [6] Beggs I. The radiology of hydatid disease. Am J Roentgenol 1985; 145: 639-648.
- [7] Czermak BV, Unsinn KM, Gotwald T, et al. Echinococcus granulosus revisite Radiologic patterns seen in pediatric and adult patients. Am J Roentgenol 2001; 177: 1051-1056.
- [8] Comert RB, Aydingoz U, Ucaner A, Arikan M. Waterlily sign on MR imaging of primary intramuscular hydatidosis of sartorius muscle. Skeletal Radiol 2003; 32: 420-423.
- [9] Zarzosa MP, Orduña Domingo A, Gutiérrez P, et al. Evaluation of six serological tests in diagnosis and postoperative control of pulmonary hydatid disease patients. Diagn Microbiol infect dis. 1999.
- [10] Chen WQ. Surgical management of complicated pulmonary hydatidosis. ChungHsoa-Wai-.Ko-Tsa-Chih 1992; 30: 216-7;254-5

Legends

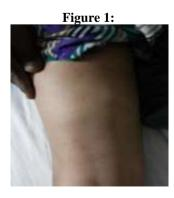

Photograph of left thigh showing cystic consistency localizedswelling occupying the anterior medial compartment.

Figure 2a:

Ultrasound image showing solitary, well-defined rounded cystic lesion having internal daughter cysts, in muscle planes of left thigh.

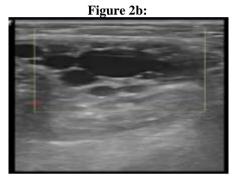

Color Doppler Ultrasound image showing no color flow within cystic lesion of left thigh.

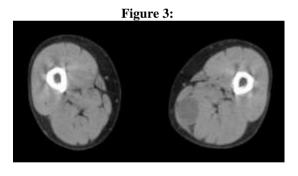

CT axial images of both thighs showingfluid attenuating cystic lesion with daughter cysts and contrast enhancing hyperattenuating internal septae, in muscle planes of left thigh.

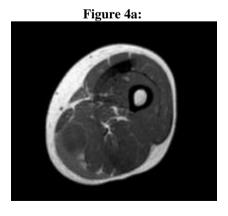

T1 weighted MRI axial image left thigh lesion showing mixed low intense signal.

Figure 4b:

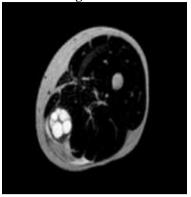

T2 weighted MRI axial image left thigh lesion showing hyper intense signal loculated daughter cysts with septae.

Figure 5a:

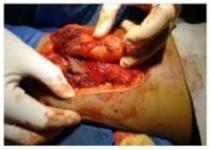

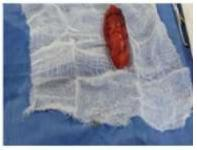

On explorationgross photograph showing a solitary mass within adductor magnus muscle of left thigh with pearly white muscle free wall.

Figure 5b:

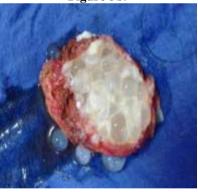

On gross section photograph showing multiple pearly white translucent cysts with gelatinous material.

Figure 5c:

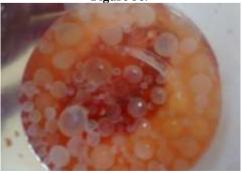

On gross section photograph showing multiple pearly white translucent cysts with gelatinous material.

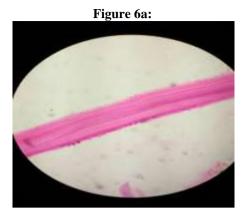

Histological photograph showingconglomerate small vesicles and cysts demarcated by a thin laminated layer with an inner germinative layer.

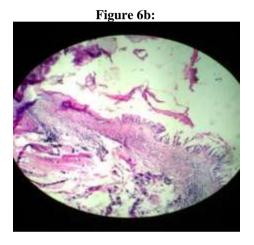

Histological photograph showingconglomerate small vesicles and cysts demarcated by a thin laminated layer with an inner germinative layer.